BANDI RAJAMALLU 08/07/2024 11:19:40

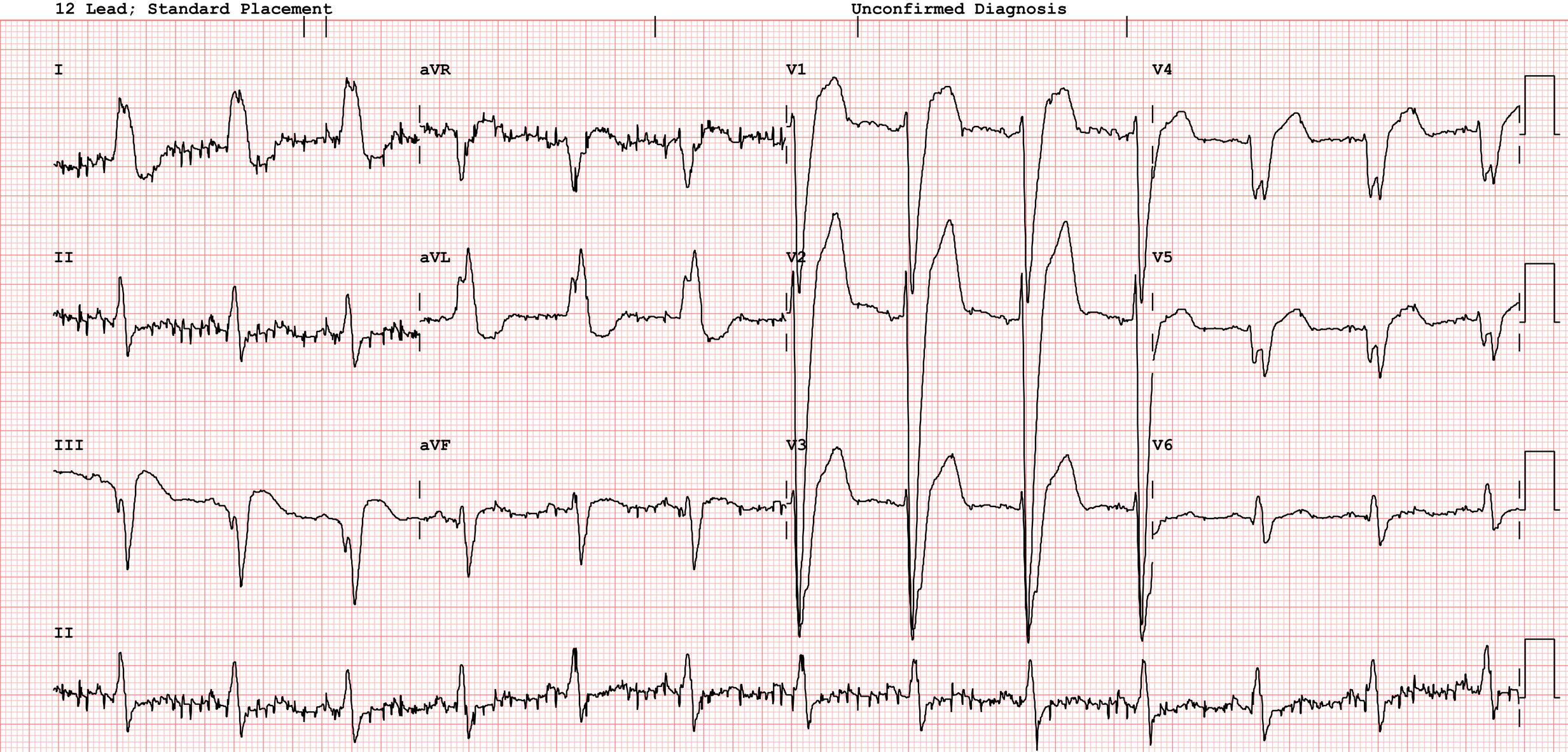
56 Years Male SRINIVASA HEART CENTRE,HNK,WGL.

Rate	77	. SINUS RHYTHM.....normal P axis, V-rate 50- 99
RR	779	. PROBABLE LEFT ATRIAL ENLARGEMENT.....P >50mS, <-0.10mV V1
PR	138	. LEFT BUNDLE BRANCH BLOCK.....QRSd>120, broad/notched R
QRSD	195	. ARTIFACT IN LEAD(S) II,aVR,aVL,aVF
QT	460	
QTcB	521	
QTcF	500	
--AXIS--		
P	58	
QRS	-25	
T	138	

- ABNORMAL ECG -

12 Lead; Standard Placement

Unconfirmed Diagnosis



Device: Speed: 25 mm/sec Limb: 10 mm/mV Chest: 10.0 mm/mV F 60~ 0.15-150 Hz 100B CL P?